Noonan Syndrome

VIKAS BHAMBHANI, MD, and MAXIMILIAN MUENKE, MD National Human Genome Research Institute, National Institutes of Health, Bethesda, Maryland

Noonan syndrome is a common genetic disorder that causes multiple congenital abnormalities and a large number of potential health conditions. Most affected individuals have characteristic facial features that evolve with age; a broad, webbed neck; increased bleeding tendency; and a high incidence of congenital heart disease, failure to thrive, short stature, feeding difficulties, sternal deformity, renal malformation, pubertal delay, cryptorchidism, developmental or behavioral problems, vision problems, hearing loss, and lymphedema. Familial recurrence is consistent with an autosomal dominant mode of inheritance, but most cases are due to de novo mutations. Diagnosis can be made on the basis of clinical features, but may be missed in mildly affected patients. Molecular genetic testing can confirm diagnosis in 70% of cases and has important implications for genetic counseling and management. Most patients with Noonan syndrome are intellectually normal as adults, but some may require multidisciplinary evaluation and regular follow-up care. Age-based Noonan syndrome–specific growth charts and treatment guidelines are available. (*Am Fam Physician.* 2014;89(1):37-43. Copyright © 2014 American Academy of Family Physicians.)

This article is one in a series coordinated by the National Human Genome Research Institute, National Institutes of Health, Bethesda, Md. A glossry of genomics terms is available at http://www. aafp.org/afp/genglossary.

CME This clinical content conforms to AAFP criteria for continuing medical education (CME). See CME Quiz Questions on page 6.

Author disclosure: No relevant financial affiliations.

Patient information: A handout on this topic, written by the authors of this article, is available at http://www.aafp.org/ afp/2014/0101/p37-s1. html. Access to this handout is free and unrestricted.

oonan syndrome is a common genetic disorder with multiple congenital abnormalities. It is characterized by congenital heart disease, short stature, a broad and webbed neck, sternal deformity, variable degree of developmental delay, cryptorchidism, increased bleeding tendency, and characteristic facial features that evolve with age. Molecular genetic testing can confirm the diagnosis in most cases, which has important implications for genetic counseling and management. Physicians should know how to diagnose Noonan syndrome because patients who have it require monitoring for a large number of potential health conditions. Age-appropriate guidelines for the management of Noonan syndrome are available.1

Epidemiology

Noonan syndrome is characterized by marked variable expressivity, which makes it difficult to identify mildly affected individuals. The incidence is one in 1,000 to 2,500 live births for severe phenotype, but mild cases may be as common as one in 100 live births.² Familial recurrence is consistent with an autosomal dominant mode of inheritance, but de novo mutations are more common, accounting for 60% of cases.³ There is no known predilection by race or sex.

Clinical Presentation

The diagnosis of Noonan syndrome depends primarily on the identification of characteristic clinical features (*Table 1*¹⁻¹¹). The clinical spectrum in children is well described, but few studies have examined medical complications in adults.³ *Figures 1 through 4* show the cardinal phenotypic features of Noonan syndrome based on patient age.⁶⁻⁸

Nonspecific prenatal anomalies common among patients with Noonan syndrome include increased nuchal translucency, polyhydramnios, and abnormal maternal serum triple screen (α -fetoprotein, human chorionic gonadotropin, and unconjugated estriol). The most common morphologic fetal anomaly is hydrothorax. Diagnosis of cardiac anomalies is rarely made prenatally. The diagnosis of Noonan syndrome should be considered in all fetuses with a normal karyotype and increased nuchal translucency, especially when cardiac anomaly, polyhydramnios, and/or multiple effusions are observed.¹²

Patients who have Noonan syndrome display clinical similarities to patients who have Turner syndrome (EDITOR'S NOTE: see http:// www.aafp.org/afp/2007/0801/p405.html). However, patients can be easily differentiated because with Turner syndrome, only females are affected (because of the loss of the X chromosome), left-side heart defects are common, developmental delay occurs less often, renal anomalies are more common, and primary

Table 1. Clinical Features of Noonan Syndrome

Cardiovascular ^{4,5}	Genitourinary ^{2,8}	Neurologic ^{1,8}
Hypertrophic cardiomyopathy	Cryptorchidism	Behavioral conditions (stubbornness, irritabili
Pulmonary stenosis, often with	Female fertility is normal	body image problems, poor self-esteem)
a dysplastic valve	Males can have fertility issues (e.g., defective	Central nervous system malformation
Dental/oral ^{1,2}	spermatogenesis caused by cryptorchidism,	Early motor milestones delay (hypotonia and
Articulation difficulty	gonadal dysfunction due to impaired	joint laxity)
High arched palate	Sertoli cell function)	Learning difficulties
Malocclusion	Malformations (renal pelvis dilation, solitary	Mild intellectual disability (33% of patients
Micrognathia	kidney, duplex collecting system)	with Noonan syndrome)
Dysmorphic facial features ^{6,7}	Puberty can be delayed in both sexes	Most individuals have normal intelligence
See Figures 1 through 4	Growth ^{2,4,8}	Speech disorders
Ears ⁸	Birth weight and length are normal	Skeletal ^{2,4}
Hearing loss	Failure to thrive and short stature (50% to	Cubitus valgus
Eves ^{2,9}	70% of patients with Noonan syndrome)	Spinal abnormality (scoliosis, talipes
Anterior segment problems	Mean final adult height is 63 to 66 inches (160 to 168 cm) in males and 59 to 61	equinovarus)
(prominent corneal nerves, cataract,	inches (150 to 155 cm) in females	Sternal deformities (pectus carinatum
anterior stromal dystrophy)	Hematologic ^{1,3,4,10,11}	superiorly, pectus excavatum inferiorly)
Nystagmus	Increased bleeding tendency (due to factor	Skin conditions ^{2,4}
Ptosis, hypertelorism, and epicanthal	deficiency, quantitative or qualitative	Dystrophic nails
folds	platelet defect)	Extra prominence on pads of fingers and toe
Refractive error	Leukemia	Follicular keratosis
Strabismus	Myeloproliferative disorder	Hyperelastic skin
Gastrointestinal ^{3,4}	Lymphatic ⁸	Moles
Feeding difficulties (poor sucking	Lymphedema	Multiple lentigines
function, prolonged feeding time,	Lymphedeniu	Nevi
recurrent vomiting and reflux)		Thick curly hair or thin sparse hair

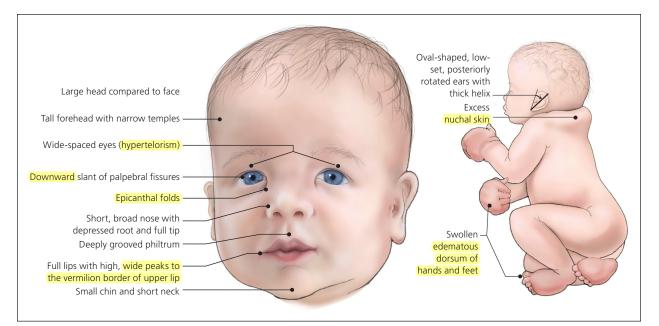

Figure 1. Newborn with Noonan syndrome.

Information from references 1 through 11.

hypogonadism causes amenorrhea and sterility.^{8,13} A number of other partially overlapping syndromes, such as cardio-facio-cutaneous syndrome, Watson syndrome, Costello syndrome, neurofibromatosis 1, and LEOPARD syndrome (lentigines, electrocardiogram conduction abnormalities, ocular hypertelorism, pulmonary stenosis, abnormal genitalia, retardation of growth, and sensorineural deafness), also can be differentiated from Noonan syndrome based on clinical features.^{8,14}

Diagnosis

Early, accurate diagnosis of Noonan syndrome is important because each patient requires an individual treatment regimen and has a different prognosis and recurrence risk. A scoring system has been devised to help diagnose patients with the condition (*Table 2*¹⁵).

Until recently, diagnosis was made solely on the basis of clinical features, but molecular genetic testing can provide confirmation in 70% of cases.⁸ Noonan syndrome is caused by mutations in the RAS/mitogenactivated protein kinase (MAPK) pathway, which is essential for cell cycle differentiation, growth, and senescence.¹⁴ Approximately one-half of the known mutations are in the protein tyrosine phosphatase nonreceptor, type 11 (PTPN 11) gene.⁸

Genetic Counseling

Most cases are sporadic. In familial cases, autosomal dominant inheritance is confirmed. The risk of Noonan syndrome developing in the sibling of an affected person is 50% if the parent is affected, but is less than 1% if the parent is unaffected. Risk of transmission to the offspring of an affected individual is 50%.⁸ Preimplantation genetic diagnosis can be offered in familial cases with known mutations.⁸

Management

Intellectual and physical abilities are normal in most adults with Noonan syndrome, but some may require multidisciplinary evaluation and regular follow-up care.¹⁶ Recently, management guidelines were developed by American and European consortia, and management is optimized by adherence

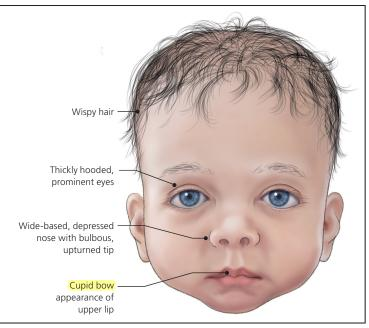

Figure 2. Infant with Noonan syndrome.

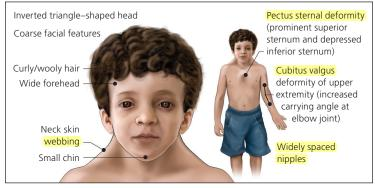

Figure 3. Child/adolescent with Noonan syndrome.

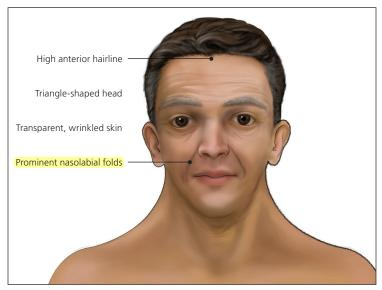

Figure 4. Adult with Noonan syndrome.

Genomics Glossary

- **Cardio-facio-cutaneous syndrome:** Characterized by cardiac abnormalities, distinctive craniofacial appearance, and cutaneous abnormalities.
- **Costello syndrome:** Characterized by growth problems, developmental delay or intellectual disability, coarse facial features, curly or sparse fine hair, soft skin with deep palmar and plantar creases, papillomata of the face and perianal region, diffuse hypotonia, joint laxity, and cardiac disease.
- **LEOPARD syndrome:** An acronym for the cardinal features of lentigines, electrocardiogram conduction abnormalities, ocular hypertelorism, pulmonary stenosis, abnormal genitalia, retardation of growth, and sensorineural deafness.
- **Neurofibromatosis 1:** Characterized by multiple café au lait spots, axillary and inguinal freckling, neurofibromas, Lisch nodules, gliomas, and osseous lesions.
- **Preimplantation genetic diagnosis:** A procedure used to decrease the chance of a particular genetic condition for which the fetus is specifically at risk by testing one cell removed from early embryos conceived by in vitro fertilization and transferring to the mother's uterus only those embryos determined not to have inherited the mutation in question.

Table 2. Diagnostic Criteria for Noonan Syndrome

A = <mark>Majo</mark> r	B = Minor
Typical facial dysmorphology (facial features vary with age and are described in Figures 1 through 4)	Suggestive facial dysmorphology
Pulmonary valve stenosis, hypertrophic cardiomyopathy, and/or electrocardiographic results typical of Noonan syndrome	Other defect
< 3rd percentile	< 10th percentile
Pectus carinatum/excavatum	Broad thorax
First-degree relative with definite Noonan syndrome	First-degree relative with suggestive Noonan syndrome
All of the following: intellectual disability, cryptorchidism, and lymphatic vessel dysplasia	One of the following: intellectual disability, cryptorchidism, or lymphatic vessel dysplasia
	 Typical facial dysmorphology (facial features vary with age and are described in Figures 1 through 4) Pulmonary valve stenosis, hypertrophic cardiomyopathy, and/or electrocardiographic results typical of Noonan syndrome 3rd percentile Pectus carinatum/excavatum First-degree relative with definite Noonan syndrome All of the following: intellectual disability, cryptorchidism, and

NOTE: Noonan syndrome is considered present if the patient has typical facial dysmorphology plus one feature from categories 2A through 6A or two categories from features 2B through 6B, or has suggestive facial dysmorphology plus two features from categories 2A through 6A or three features from categories 2B through 6B.

Adapted with permission from van der Burgt I, Berends E, Lommen E, van Beersum S, Hamel B, Mariman E. Clinical and molecular studies in a large Dutch family with Noonan syndrome. Am J Med Genet. 1994;53(2):190.

- RAS/mitogen-activated protein kinase (MAPK) pathway: Essential in the regulation of the cell cycle, differentiation, growth, and cell senescence, all of which are critical to normal development. Mutations in the genes that encode for the pathway have profound effects on development.
- **Turner syndrome:** A chromosomal abnormality in which one X chromosome is absent; 45,X karyotype.
- Variable expressivity: The range of signs and symptoms that can occur in different persons with the same genetic condition.
- Watson syndrome: An autosomal dominant disorder characterized by pulmonary stenosis, café au lait spots, decreased intellectual ability, and short stature. Most affected individuals have a large head, Lisch nodules, and neurofibromas.

to age-specific guidelines that emphasize screening and testing for common health issues.^{1,17} Referral to a clinical geneticist for assistance in the diagnosis and management of Noonan syndrome, including determining the appropriateness and sequence of genetic testing, may be helpful.^{1,8} Clinical growth charts are also available via a European network at http://www.dyscerne. org. *Table 3* lists system-based management guidelines to assist physicians caring for patients with Noonan syndrome and their families.^{1,8,17} *Table 4* describes when Noonan syndrome should be suspected.

Resources

The following education, support, referral, and research websites are useful for physicians and for their patients who have Noonan syndrome:

- GeneTests (www.genetests.org)
- Genetics Home Reference (http://ghr. nlm.nih.gov/condition/noonan-syndrome)

The authors thank Judith E. Allanson, MD, and Darryl Leja for their assistance with the preparation of the manuscript.

Figures 1 through 4 provided by Darryl Leja, National Human Genome Research Institute, National Institutes of Health, Bethesda, Md.

System-based ntervention	Clinical issue	Timing of intervention	Comments
Auditory	Hearing loss	Hearing tests in infancy and/or at diagnosis	_
		Annual hearing test throughout childhood	
Cardiovascular	Congenital heart defects	At the time of diagnosis and regular follow-up with cardiologist Children and adults without heart disease on initial evaluation should have cardiac reevaluation every five years	Cardiac consultation, echocardiography, and electrocardiography
Dental	Dental malocclusion	Oral examination by primary care physician at each visit Dental referral between one and two years of age, with annual dentist visits thereafter	_
Dermatologic	See Table 1 for common skin findings	Referral as indicated	_
Developmental	Behavioral disorders Developmental delay Learning difficulties Mild intellectual disability Speech disorders	Development assessment annually (beginning in second half of first year of the patient's life or at diagnosis) Baseline neuropsychologic assessment at primary school entry	If screening results are abnormal, consider appropriate intervention
ndocrine	Delayed puberty Hypothyroidism Short stature	Referral as indicated	Endocrine evaluation for growth hormone therapy to treat short stature and hormone therapy for delayed puberty Thyroid function tests if patient shows signs and symptoms of hypothyroidism
Gastroenterologic	Feeding difficulties	Referral as indicated	Appropriate therapeutic intervention as needed (e.g., swallowing study, speech therapy, reflux studies)
Genetic	To confirm diagnosis, genetic counseling and genotype- phenotype correlation	Referral as indicated	_
Growth	Failure to thrive Short stature Slow growth	At the time of diagnosis, three times a year for the first three years, then annually	Monitor and plot growth on Noonan syndrome age-based growth charts
lematologic	Increased bleeding tendencies (factor deficiency, quantitative or qualitative platelet defect)	Baseline coagulation screen at diagnosis or after six to 12 months of age if screening was initially performed during infancy or whenever diagnosis is made	If bleeding symptoms: First-tier: Baseline coagulation screen (complete blood count, prothrombin tim activated partial thromboplastin time) Second-tier (in consultation with hematologist): Specific factor assay and platelet function studies
ymphatic	Lymphatic vessel dysplasia, hypoplasia, or aplasia	Referral as indicated	Refer patients with lymphedema to lymphedema clinic (contact National Lymphedema Network; www.lymphnet.org

Table 3. Guidelines for Management of Noonan Syndrome

System-based intervention	Clinical issue	Timing of intervention	Comments
Metabolic	Failure to thrive Inadequate weight gain	Referral as indicated	Dietary assessment and nutrition intervention
Neurologic	Arnold-Chiari malformation Craniosynostosis Headaches Hydrocephalus Seizures	Referral as indicated	Physician should have a low threshold for investigating neurologic symptoms (electroencephalography, magnetic resonance imaging of the brain)
Ocular	Dysmorphic findings Vision problems	Detailed eye examination in infancy and/or at diagnosis Eye reevaluation as indicated if abnormal or every two years thereafter	_
Pregnancy	Congenital heart defects Effusion Hydrops fetalis Increased nuchal translucency Polyhydramnios Renal anomalies	Per obstetrician's recommendation	Chorionic villus sampling or amniocentesis for diagnosis if indicated Fetal ultrasonography and echocardiography
Renal	Renal anomalies (e.g., pyeloureteral stenosis, hydronephrosis)	Renal ultrasonography at the time of diagnosis	Increased risk of urinary tract infection if structural anomaly found, consider antibiotic prophylaxis and evaluation by nephrologist
Reproductive	Female fertility normal ⁸ Male fertility problems related to defective spermatogenesis caused by cryptorchidism or gonadal dysfunction due to impaired Sertoli cell function	Orchiopexy if testes undescended by one year of age	Fertility clinic evaluation in males
Skeletal	Pectus deformity of sternum Spinal abnormality	Annual examination of chest and back	If screening abnormal, consider radiography of the spine
Surgical and anesthesia risk	Increased risk of complications due to a cardiac disorder, increased bleeding tendency, or craniofacial and/or vertebral anomalies	Referral as indicated	See cardiovascular, hematology, and skeletal management recommendations

Table 4. When to Suspect Noonan Syndrome

Noonan syndrome should be considered in anyone who presents with two or more of the following:

Characteristic facial features (Figures 1 through 4) Developmental delay and/or learning disability Heart defect Pubertal delay and/or infertility

Short stature

Typical chest deformity Undescended testes

First-degree relative who has Noonan syndrome or any of the above features

The Authors

VIKAS BHAMBHANI, MD, is a clinical genetic fellow at the National Human Genome Research Institute, National Institutes of Health, Bethesda, Md.

MAXIMILIAN MUENKE, MD, is chief of the Medical Genetics Branch at the National Human Genome Research Institute, and director of the Medical Genetics and Genomic Medicine residency and fellowship training programs at the National Institutes of Health.

Address correspondence to Maximilian Muenke, MD, Medical Genetics Branch, National Human Genome

www.aafp.org/afp

SORT: KEY RECOMMENDATIONS FOR PRACTICE

SORT. RET RECOMMENDATIONS FOR FRACTICE			
Clinical recommendation	Evidence rating	References	Comments
The diagnosis of Noonan syndrome should be considered in all fetuses with a normal karyotype and increased nuchal translucency, especially when cardiac anomaly, polyhydramnios, and/or multiple effusions are observed.	С	12	_
Management of patients with Noonan syndrome is optimized by adherence to age-specific guidelines that emphasize screening and testing for common health issues.	С	1, 17	U.S. and United Kingdom age-specific guidelines are available.
Referral to a clinical geneticist for assistance in diagnosis and management of Noonan syndrome may be helpful.	С	1	_
The appropriateness and sequence of genetic testing should be determined by a clinical geneticist.	С	8	Mutation testing will prove a diagnosis in approximately 70% of cases. Mutation testing may benefit a family if reproductive decisions depend on this information.

A = consistent, good-quality patient-oriented evidence; B = inconsistent or limited-quality patient-oriented evidence; C = consensus, disease-oriented evidence, usual practice, expert opinion, or case series. For information about the SORT evidence rating system, go to http://www.aafp.org/afpsort.

Research Institute, National Institutes of Health, 35 Convent Dr., MSC 3717, Bldg. 35, Room 1B-203, Bethesda, MD 20892-3717 (e-mail: mamuenke@mail.nih.gov). Reprints are not available from the authors.

REFERENCES

- Romano AA, Allanson JE, Dahlgren J, et al. Noonan syndrome: clinical features, diagnosis, and management guidelines. *Pediatrics*. 2010;126(4):746-759.
- Mendez HM, Opitz JM. Noonan syndrome: a review. Am J Med Genet. 1985;21(3):493-506.
- Shaw AC, Kalidas K, Crosby AH, Jeffery S, Patton MA. The natural history of Noonan syndrome: a long-term follow-up study. *Arch Dis Child*. 2007;92(2):128-132.
- Sharland M, Burch M, McKenna WM, Paton MA. A clinical study of Noonan syndrome. Arch Dis Child. 1992; 67(2):178-183.
- Raaijmakers R, Noordam C, Noonan JA, Croonen EA, van der Burgt CJ, Draaisma JM. Are ECG abnormalities in Noonan syndrome characteristic for the syndrome? *Eur J Pediatr.* 2008;167(12):1363-1367.
- Allanson JE, Hall JG, Hughes HE, Preus M, Witt RD. Noonan syndrome: the changing phenotype. *Am J Med Genet*. 1985;21(3):507-514.
- 7. Allanson JE. Noonan syndrome. J Med Genet. 1987; 24(1):9-13.
- 8. Allanson JE, Roberts AE. Noonan syndrome. Gene-Tests: Reviews. National Center for Biotechnology Infor-

mation. http://www.ncbi.nlm.nih.gov/books/NBK1124. Accessed May 23, 2013.

- Lee NB, Kelly L, Sharland M. Ocular manifestations of Noonan syndrome. *Eye (Lond)*. 1992;6(pt 3):328-334.
- Kratz CP, Niemeyer CM, Castleberry RP, et al. The mutational spectrum of PTPN11 in juvenile myelomonocytic leukemia and Noonan syndrome/myeloproliferative disease. *Blood.* 2005;106(6):2183-2185.
- Jongmans MC, van der Burgt I, Hoogerbrugge PM, et al. Cancer risk in patients with Noonan syndrome carrying a PTPN11 mutation. *Eur J Hum Genet*. 2011;19(8): 870-874.
- Baldassarre G, Mussa A, Dotta A, et al. Prenatal features of Noonan syndrome: prevalence and prognostic value. *Prenat Diagn*. 2011;31(10):949-954.
- Morgan T. Turner syndrome: diagnosis and management. Am Fam Physician. 2007;76(3):405-410.
- Tidyman WE, Rauen KA. The RASopathies: developmental syndromes of Ras/MAPK pathway dysregulation. *Curr Opin Genet Dev.* 2009;19(3):230-236.
- van der Burgt I, Berends E, Lommen E, van Beersum S, Hamel B, Mariman E. Clinical and molecular studies in a large Dutch family with Noonan syndrome. *Am J Med Genet*. 1994;53(2):187-191.
- 16. van der Burgt I. Noonan syndrome. Orphanet J Rare Dis. 2007;2:4.
- Noonan Syndrome Guideline Development Group. Management of Noonan syndrome. A clinical guideline. http://www2.dyscerne.org. Accessed May 23, 2013.